le 04 Février 2020

Saliou Sobel Ndour, M, 27 ans

Docteur Pascal GIUDICELLI
221 33 860 94 94

OD - Audiogramme - OG



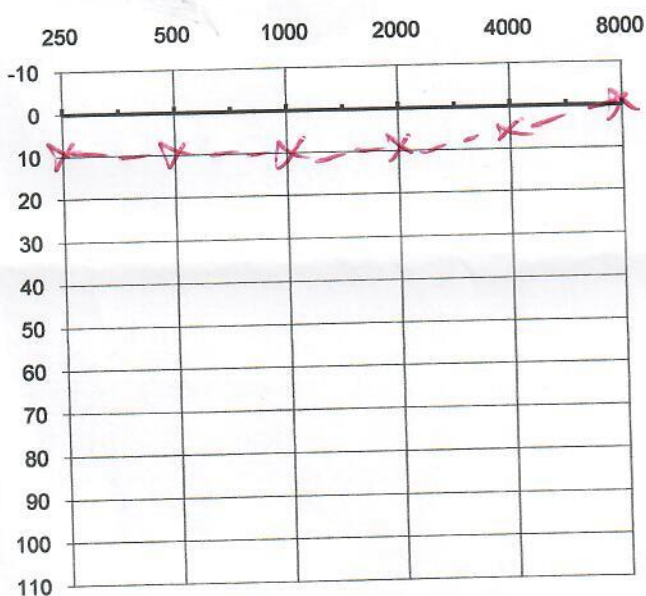

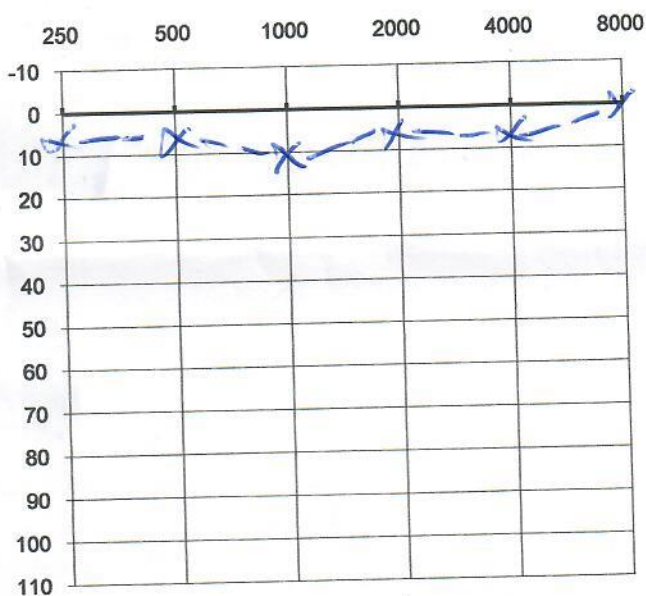

Perte	OD	OG
moyenne	0	0

WEBER	250	500	1000	2000	4000	8000
front	0	0	0	0	0	0

RS ipsi	droit
500	0
1000	0
2000	0
4000	0

tympano	droite	gauche
VCA en ml	0	0
POM	0	0
CS en ml	0	0
Ampl en daF	0	0

RS ipsi	gauche
500	0
1000	0
2000	0
4000	0

TYMPANOMETRIE OD



TYMPANOMETRIE OG



Observations: assourdissement controlatéral

AUDIOGRAMME TONAL:

normal à jnr

TYMPANOMETRIE:

REFLEXES STAPEDIENS:

Dr Pascal GIUDICELLI

O.R.L.

Complexe Médical Corniche Ouest
(Imodium) Tél. 33 860 94 94