BTL-08 SD3 DIAG 30.32 FW:4.75.0000
Aut

Age:0 Sexe:Masculin 13/06/2023 08:32:54 Médecin CORREA

25mm/s
10mm/mV
50Hz ADS 1.5s



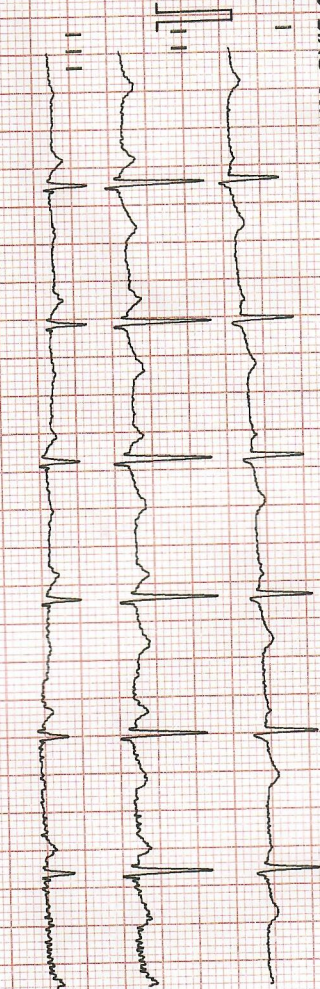

HR = 82



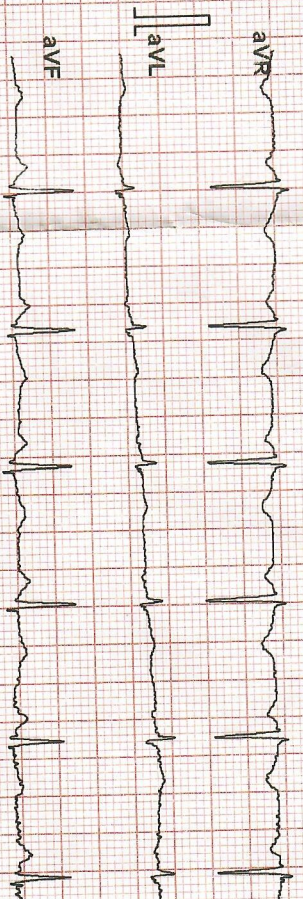

HR = 82



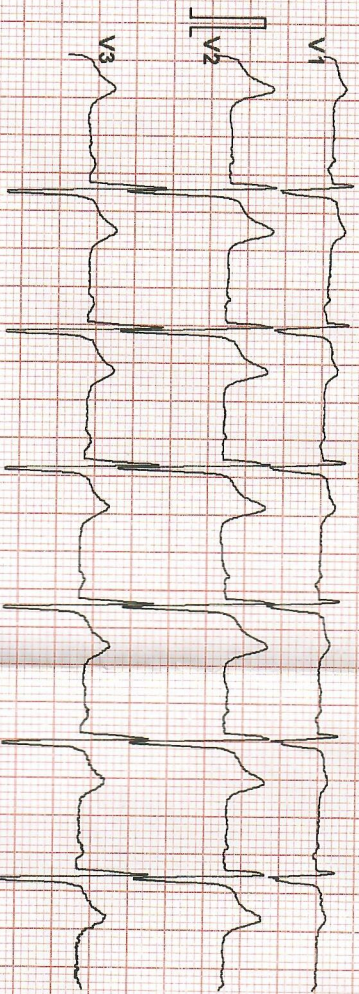

HR = 82



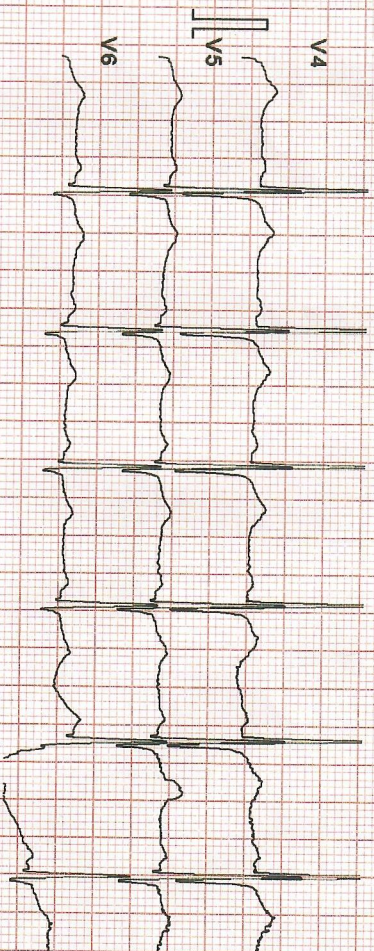

uv1	P+	P-	Q	R	S	R'	S'	T+	T-	ST	STS [uv/s]	SF	81 t/min
49	-	-	-	667	-140	-	-	132	-	-8	471	P	742 ms
163	-	-	-101	1071	-188	-	-	168	-	-22	596	RR	102 ms
123	-	-	-53	463	-65	-	-	46	-	-13	153	QRS	116 ms
VR	-	-102	-	59	-869	142	-	-	-	18	-521	PQ	130 ms
VL	-	-41	-	173	-65	-	-	-	-	3	131	QT	356 ms
VF	-	-78	-	769	-125	-	-	56	-	20	386	QTc	413 ms
1	-	-	-	296	-670	-	-	108	-	-45	446	axis P	71°
2	-	-	-	617	-1340	-	-	171	-	45	1635	axis QRS	50°
3	-	-	-	1005	-1276	-	-	562	-	87	1322	axis T	32°
4	-	-	-	2149	-1013	-	-	371	-	37	971		
5	-	-	-107	1819	-512	-	-	211	-	-19	512		
6	-	-	-101	1346	-261	-	-	122	-	-32	541		
69	-	-	-	-	-	-	-	149	-	-7	-		

ECG NORMAL
DETECTION D'UN COMPLEXE VENTRICULAIRE ABERRANT
RYTHME SINUSAL

Wuadaw D. HARRIS
13-06-2023