**Remove Watermark** 

Wondershare PDFelement

Catalog	
numérisation0016 ·····	• 1
numérisation0017 ·····	• 2
numérisation0018 ·····	• 3

Nondersmane Nonderennent

**Remove Watermark** 

## Wondershare PDFelement

## **COMPTE RENDU D'ECHO-DOPPLER CARDIAQUE**

NOM: Dozann A MOTIF: . H.T.A	TKpan Parminage:	3500	SEXE: M.	
AORTE :	DIAMETRE: 333	OUVERTURE DES SIG	GMOIDES: 2, 13	°C.
<u>OREILLETTE GAUCHE</u> :		NDL <u>OG</u> : 1,3 AO:		
VENTRICULE GAUCHE :	DTD : 5	47 L2	DTS: 3400	
SEPTUM INTER-VENTRICU		ED: 1.24	L: ES: 7, 7	13 cm.
PAROI POSTERIEURE			16 ES:16	
VALVES MITRALES	MORPHOLOGIE : Nor	mod CINE	TIQUE: Marw	lala
	PENTE EF : 11,3	3 cm/s AMPI	LITUDE: 7.00C	_`
VALVES TRICUSPIDES :	0	SURF	ACE: 597C	3.
VENTRICULE DROIT :	Natural			
PERICARDE :	Del			
DOPPLER : E	IA>+			
CONCLUSION: HIVE CA	ncentingue a	va dil.	atalian a	1 - Sarellit

gauchen Bonne cinitizen at fordien du Ki F. Ejection a 76% De teur Jihad JAAFAR CARDIOLOGUE E R SENEGAL

Remove Watermark



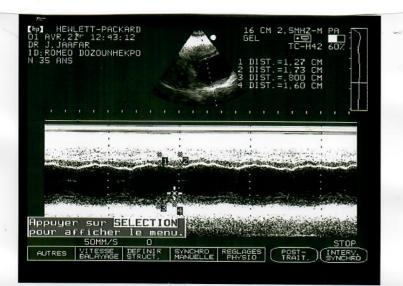

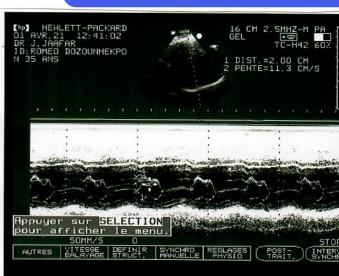

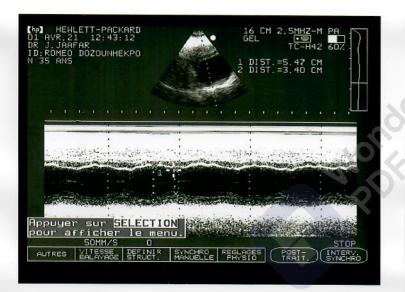

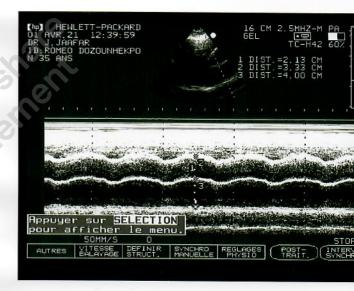

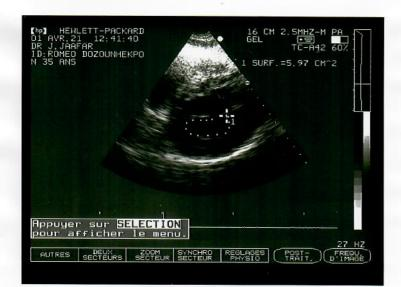

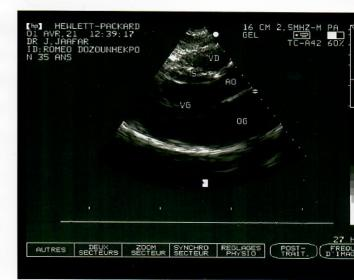

Wondershare PDFelement





