

ID : 000509

Ethnicity : Caucasian

Technician :

Gender : Male

Fixation : OD(R) Macula / OS(L) Macula

Name : FRANCISCUS WILLEM GOLJARTS

DOB : 21/01/1988 Age : 33

Scan : Line(6,0mm - 1024)

OD(R)TopQ Image Quality : **98**
Capture Date : 01/12/2021

mode : Fine(2.0.7)



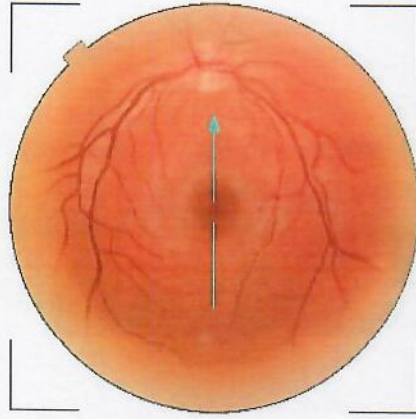

Red-free

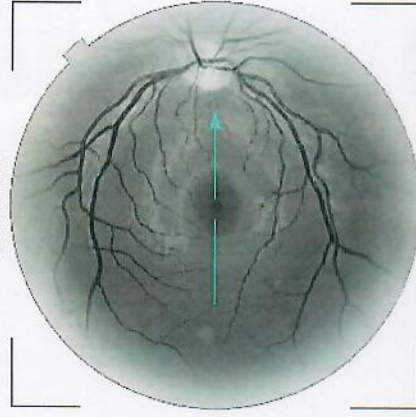

**OS(L)**TopQ Image Quality : **99**
Capture Date : 01/12/2021

mode : Fine(2.0.7)



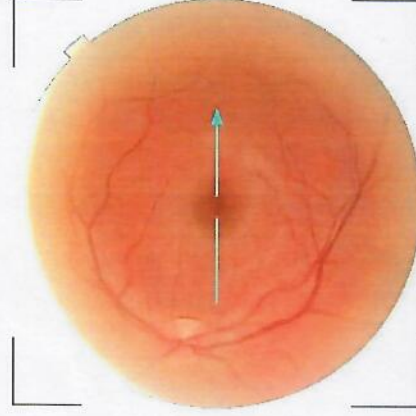

Red-free



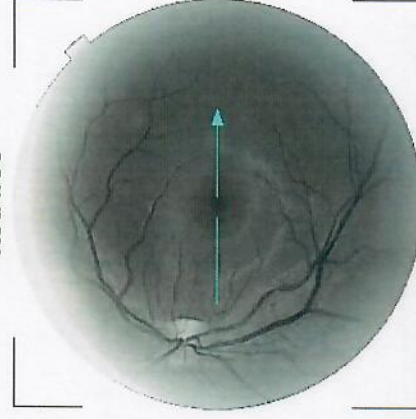

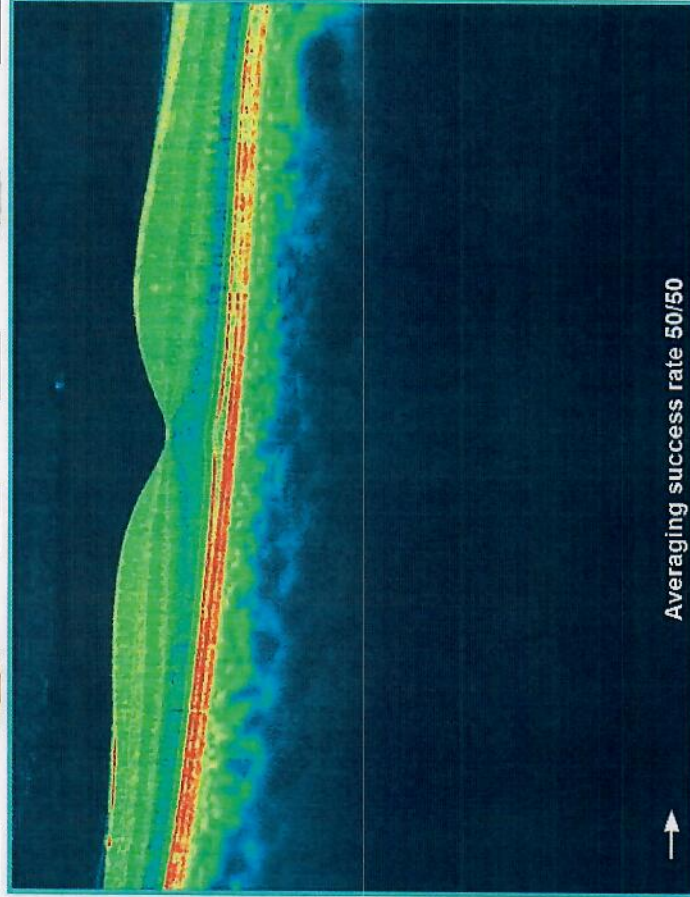

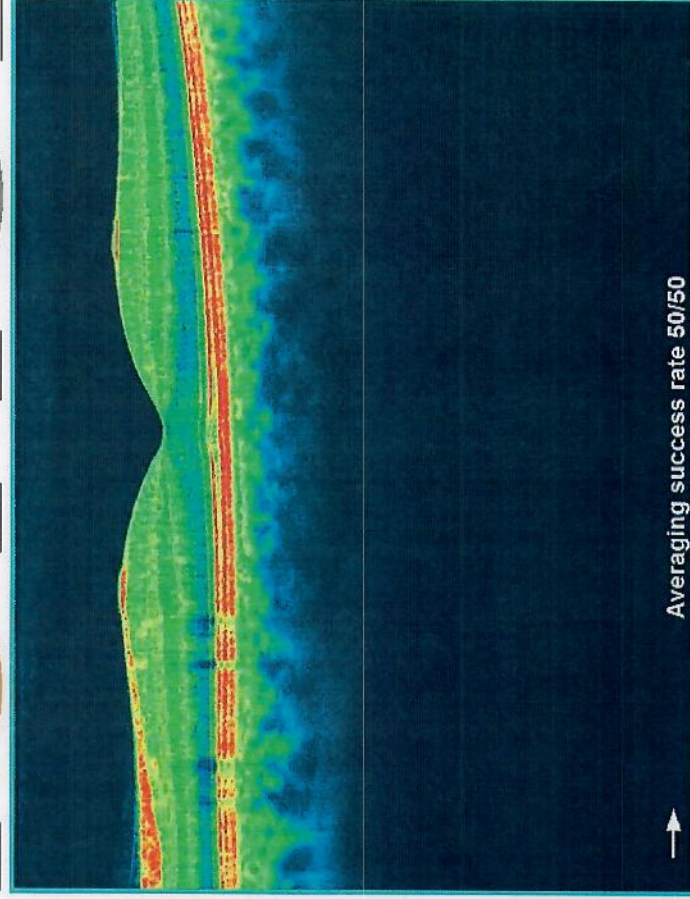

Comments :

Signature :

Date :

ID : 000509

Name : FRANCISCUS WILLEM GOLJARTS

Ethnicity : Caucasian

Gender : Male

DOB : 21/01/1988 Age : 33

Technician :

Fixation : OD(R) Macula / OS(L) Macula

Scan : 3D(6.0 x 6.0mm - 512 x 128)

OD(R)**54**TopQ Image Quality :
Capture Date : 01/12/2021

mode : Fine(2.0.7)

Retinal thickness map ILM - OS/RPE / Red-free



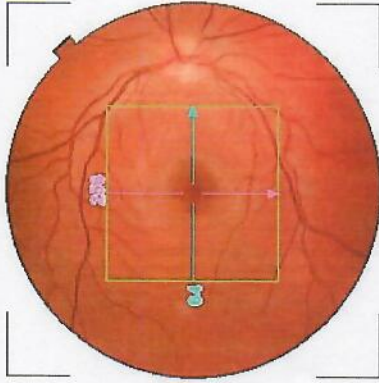

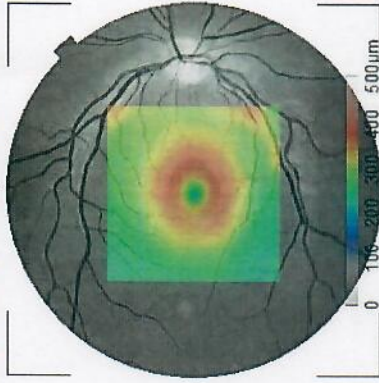

Retinal thickness ILM - OS/RPE(μm)



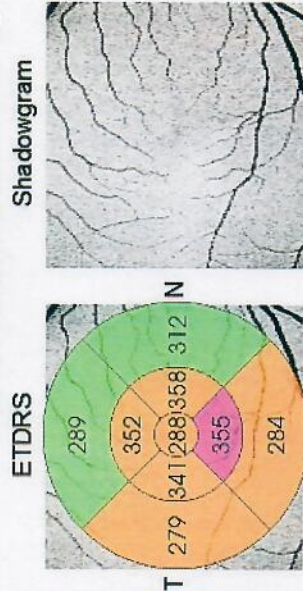

Shadowgram



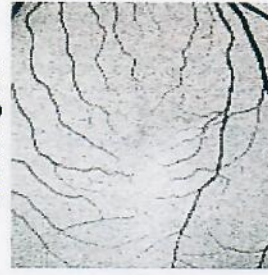

Average Thickness (μm)

Center Thickness (μm)

Total Volume (mm³)

ILM - OS/RPE Map

OS/RPE Surface

S

**OS(L)****55**TopQ Image Quality :
Capture Date : 01/12/2021

mode : Fine(2.0.7)

Retinal thickness map ILM - OS/RPE / Red-free



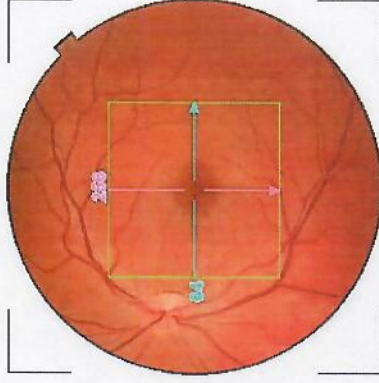

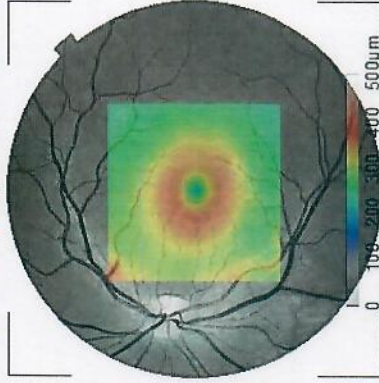

Retinal thickness ILM - OS/RPE(μm)



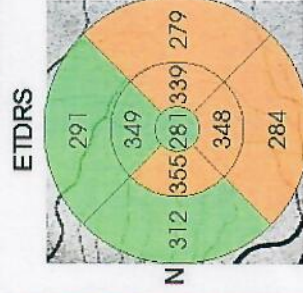

Shadowgram



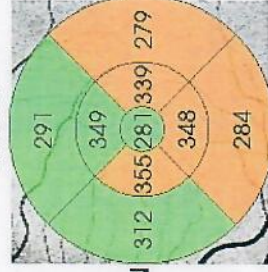

Average Thickness (μm)

Center Thickness (μm)

Total Volume (mm³)

ILM - OS/RPE Map

OS/RPE Surface

S



Comments :

Signature :

Date :

ID : 000509

Ethnicity : Caucasian

Technician :

Name : FRANCISCUS WILLEM GOLJARTS

Fixation : OD(R) Wide

Scan : 3D Wide(12.0 x 9.0mm - 512 x 128)

OD(R)

TopQ Image Quality : 37

mode : Fine(2.0.7)

Capture Date : 01/12/2021

Color photo



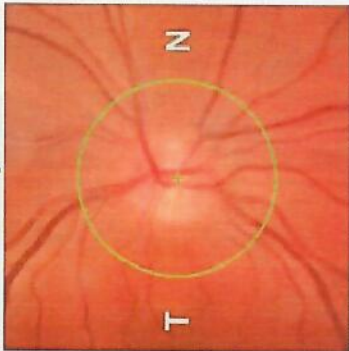

RNFL ThicknessMap



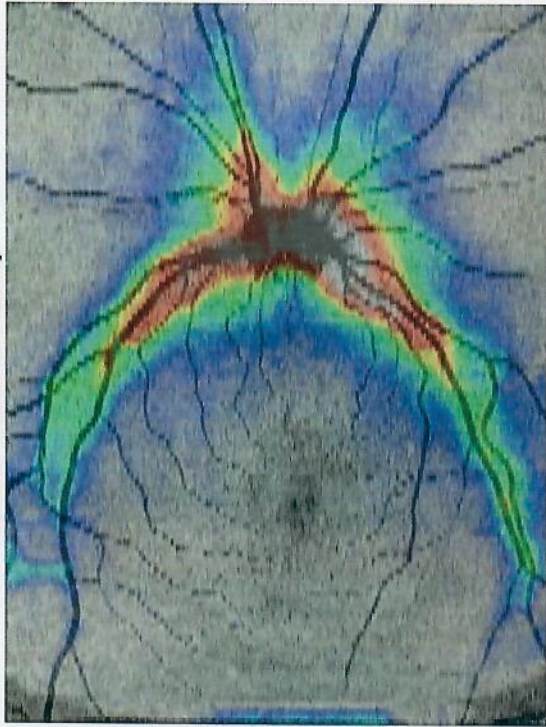

RNFL Circular Tomogram / Thickness



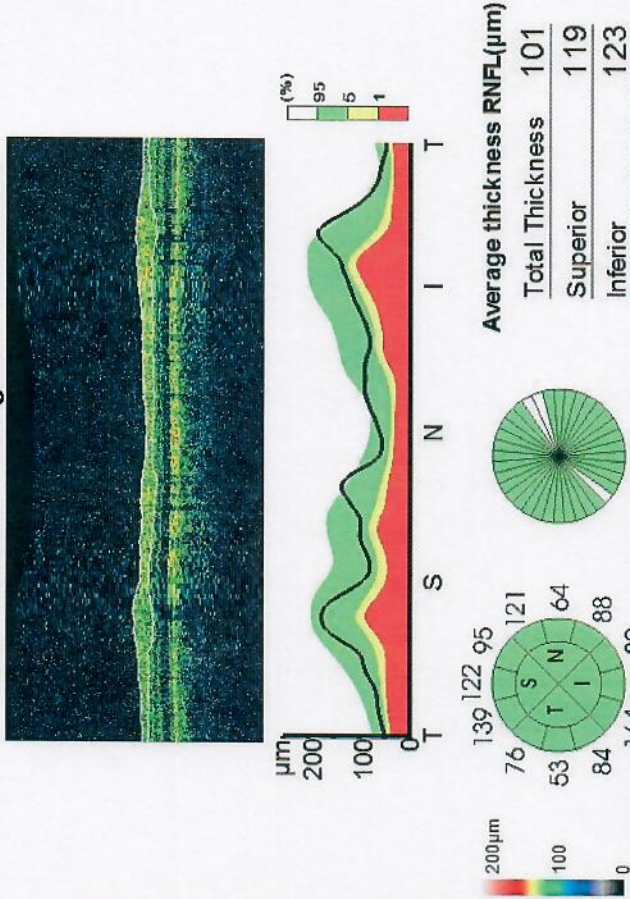

GCL++ Macula 6Sector Grid



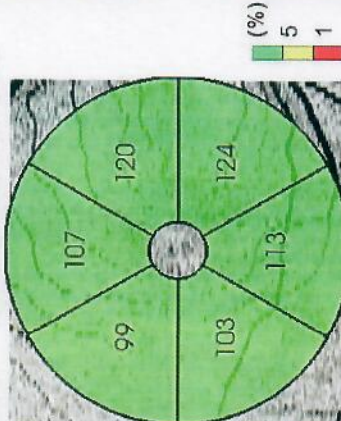

GCL+ Macula 6Sector Grid



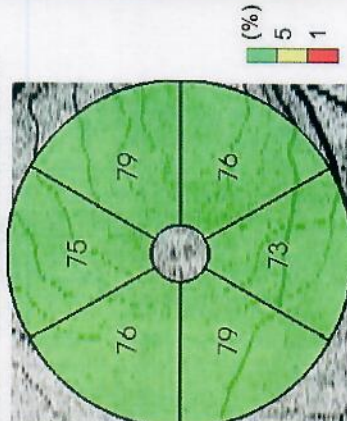

SuperPixel-200 (Disc:RNFL/Macula:GCL++)



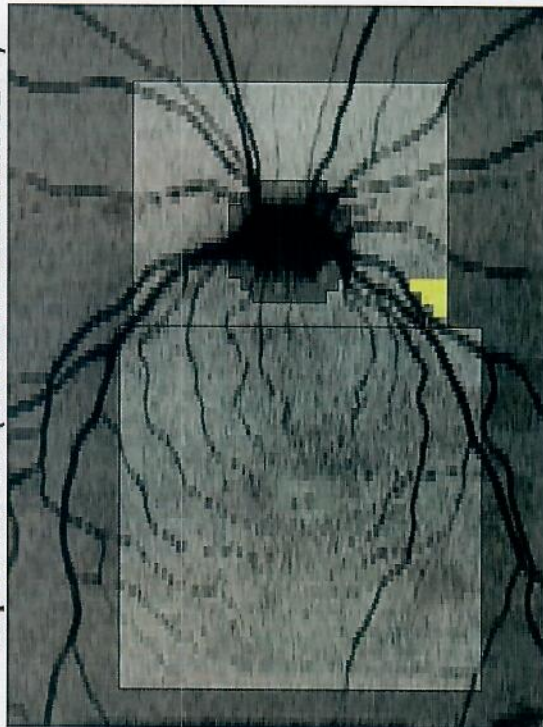

Disc Topography



Margin
Disc
Cup

Disc Area	(mm ²)	1,99
Cup Area	(mm ²)	0,25
Rim Area	(mm ²)	1,73
C/D Area Ratio		0,13
Linear CDR		0,36
Vertical CDR		0,40
Cup Volume	(mm ³)	0,02
Rim Volume	(mm ³)	0,33
Horizontal D.D	(mm)	2,21
Vertical D.D	(mm)	1,09

Vertical Tomogram



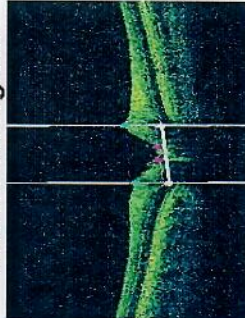

Disc parameters are determined at the reference plane height of 60 microns from the RPE plane in this version.

Comments :

Signature :

Date :

ID : 000509

Ethnicity : Caucasian

Technician :

Name : FRANCISCUS WILLEM GOLJARTS

Gender : Male

Fixation : OS(L) Wide

DOB : 21/01/1988 Age : 33

Scan : 3D Wide(12.0 x 9.0mm - 512 x 128)

OS(L)

TopQ Image Quality : 41

mode : Fine(2.0.7)

Capture Date : 01/12/2021

Color photo



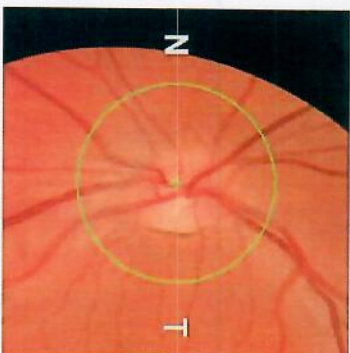

RNFL ThicknessMap

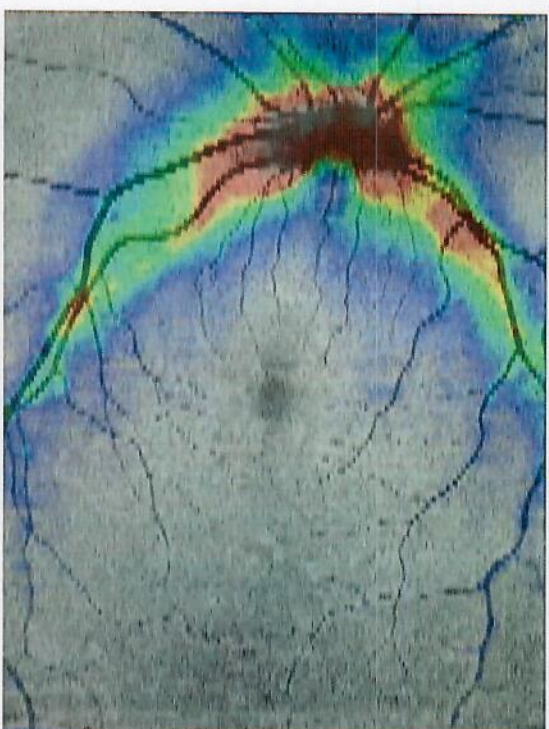

200 μm
100
0

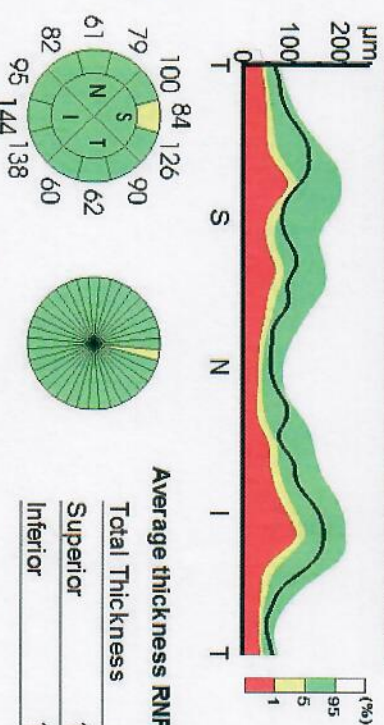

Average thickness RNFL(μm)

Total Thickness	94
Superior	103
Inferior	126

SuperPixel-200 (Disc:RNFL/Macula:GCL++)



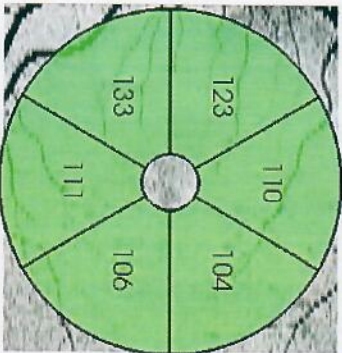

1 5 (%)



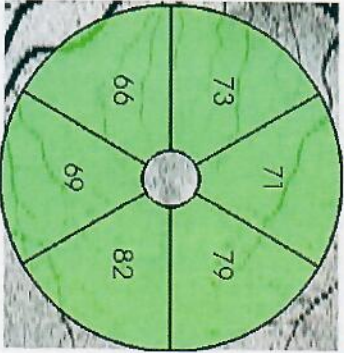

1 5 (%)



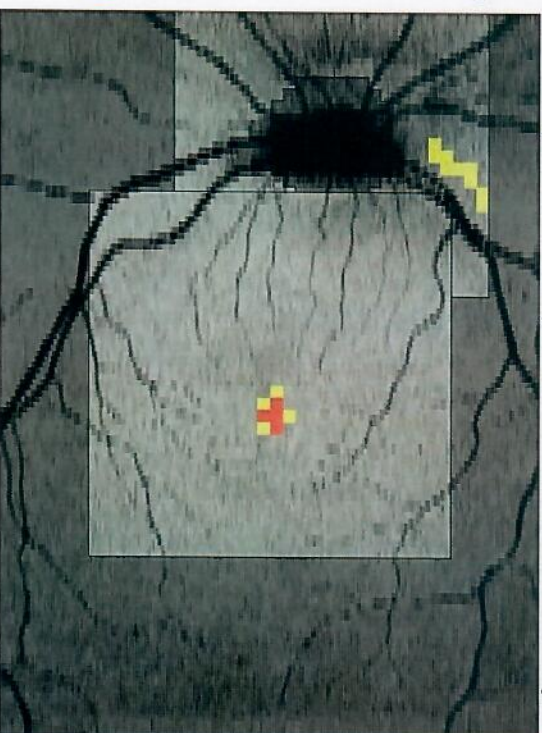

1 5 (%)

Margin
Disc
Cup

Disc Topography

Disc Area	(mm ²)	1.86
Cup Area	(mm ²)	0.34
Rim Area	(mm ²)	1.52
C/D Area Ratio		0.19
Linear CDR		0.43
Vertical CDR		0.57
Cup Volume	(mm ³)	0.03
Rim Volume	(mm ³)	0.28
Horizontal D.D	(mm)	2.21
Vertical D.D	(mm)	1.00

Disc parameters are determined at the reference plane height of 60 microns from the RPE plane in this version.

Vertical Tomogram



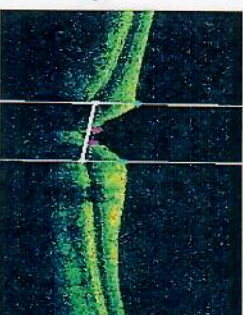

Comments :

Signature :

Date :



CLINIQUE BELLEVUE

Docteur Talal ATTYE

Diplômés d'Etudes Spéciales d'Ophtalmologie
Lauréat de la Faculté de Médecine de Paris

MALADIES ET CHIRURGIES DES YEUX
LENTILLES DE CONTACT - CHAMP VISUEL
OPHTALMO DIABETOLOGIE - ECHOGRAPHIE
ANGIOGRAPHIE - PHOTOCOAGULATION AU LASER
CHIRURGIE REFRACTIVE-

Sur Rendez-vous

Tél. : Cab. : 33 821 05 86 - 33 842 79 19
Fax : 33 823 34 70 - Email : atalal@live.fr
Cap Manuel Corniche Est en face
du Terminus de l'ancien Palais de Justice

Dakar, le 1. 12. 2021

M GOLTJARS VALLINEN

Consultation OCT -

OCT Asculaire

dans le limite de la Normal

A noter un épaississement de la rétine
centrale dans la région temporelle sans signification
pathologique

OCT papillaire et vitreux

Normal aux yeux

CLINIQUE BELLEVUE
Dr Talal ATTYE
Ophtalmologue
Cap Manuel Corniche Est - Dakar
Tél: 33 821 05 86

Rapporter l'ordonnance à la prochaine consultation