Aut

26mm/s
10mm/mV
50Hz ADS 1,5s







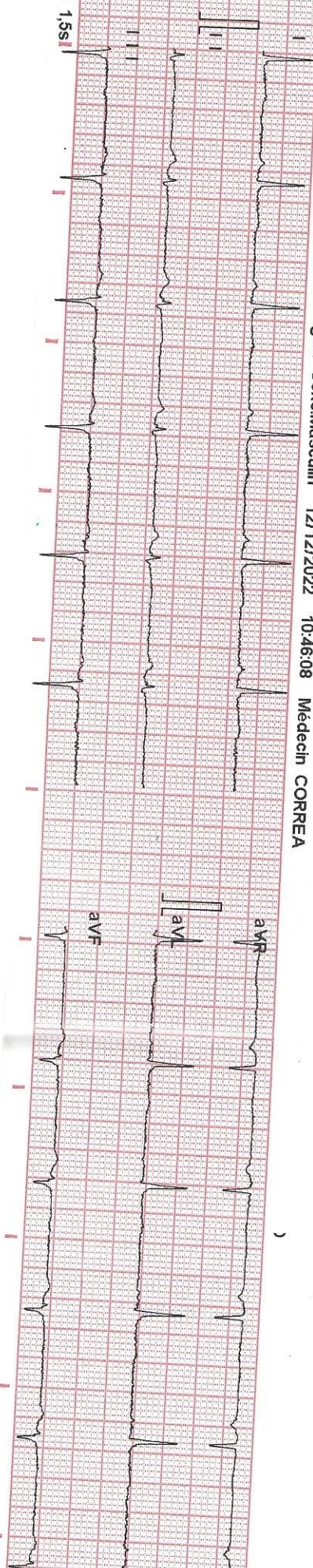

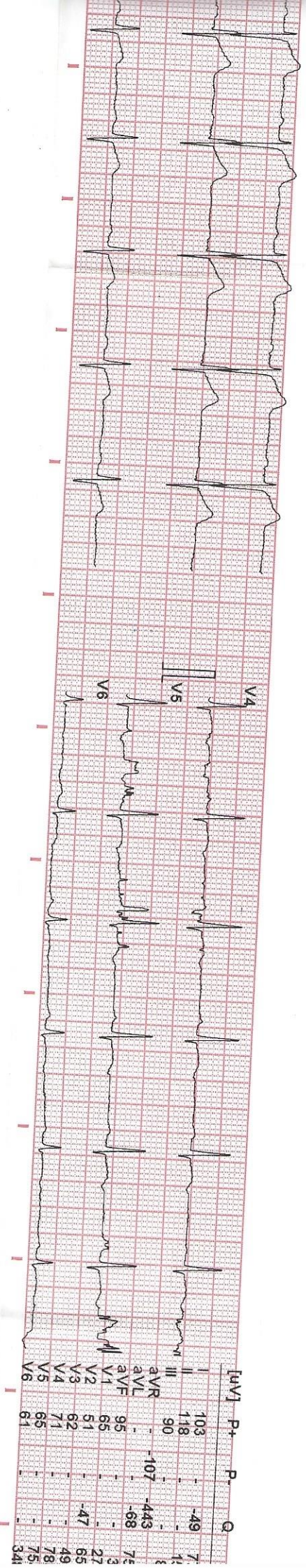

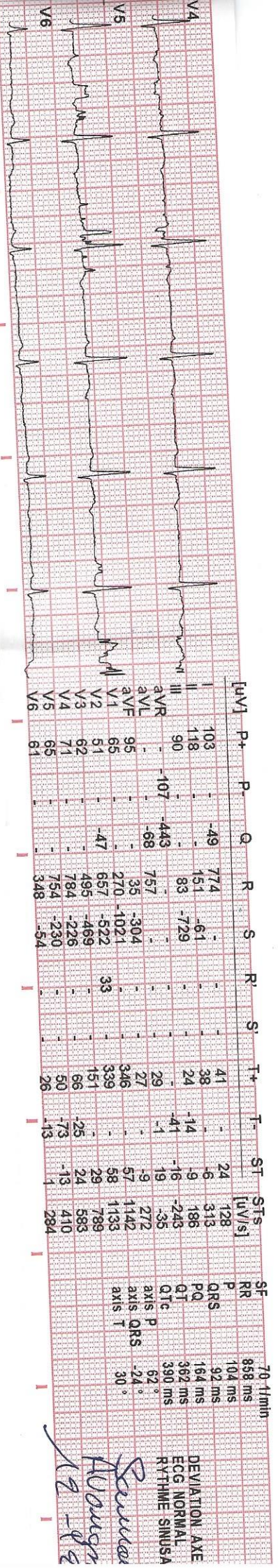

76 1/min
 DEVIATION AXE
 ECG NORMAL
 RHYTHM SINUS
 Deviation
 12-12