PIL-08 SU3 DIAG 30.32 FW:4.75.0000
Aut

Age:0 Sexe:Masculin 16/11/2022 09:55:28 Médecin CORREA

25mm/s
10mm/mV
50Hz ADS 1.5s



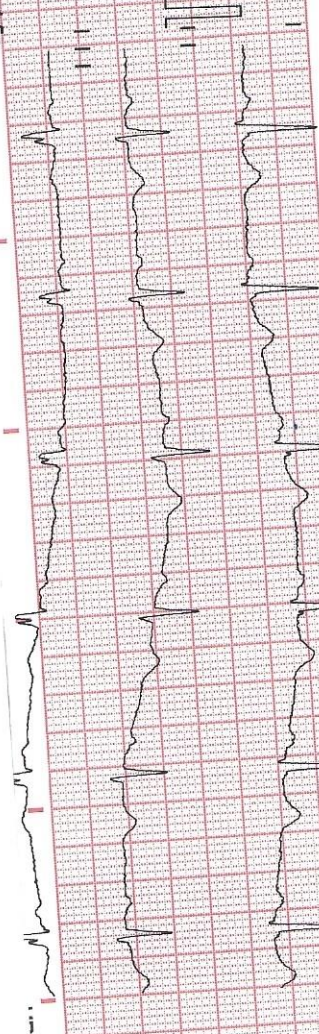

aVR
aVL
aVF







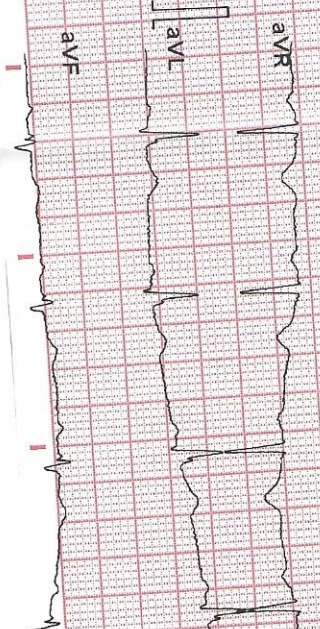

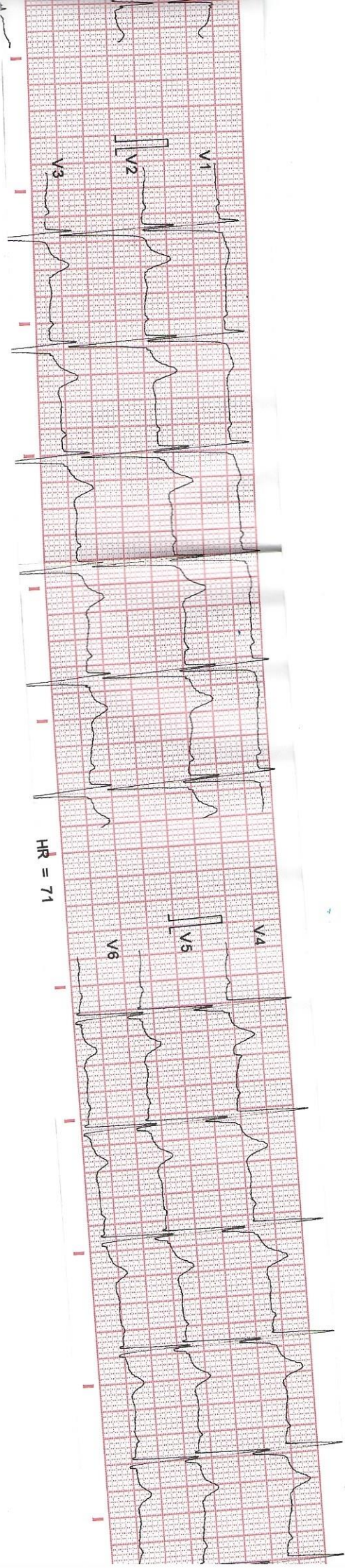

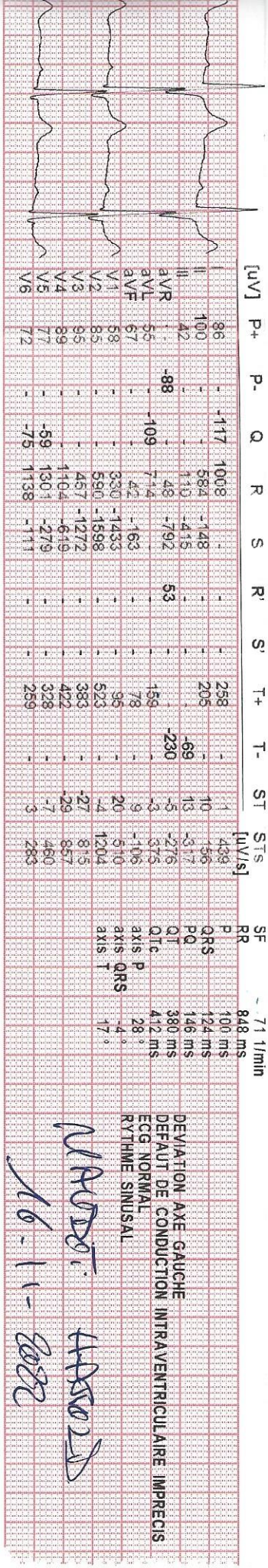

[uV]	P+	P-	Q	R	S	R'	S'	T+	T-	ST	STs
I	86	-	-117	1008	-	-	-	258	-	1	459
II	100	-	-	584	-148	-	-	206	-	10	136
III	42	-	-	110	-415	-	-	-69	-	13	-317
aVR	-88	-	-	48	-792	53	-	-230	-	-5	-278
aVL	55	-	-109	714	-	-	-	159	-	9	375
aVF	67	-	-	42	-163	-	-	78	-	20	-106
V1	58	-	-	330	-1433	-	-	96	-	9	510
V2	85	-	-	590	-1598	-	-	523	-	-4	1204
V3	95	-	-	457	-1272	-	-	383	-	-27	815
V4	89	-	-	1104	-619	-	-	422	-	-29	857
V5	77	-	-59	1301	-279	-	-	328	-	-7	460
V6	72	-	-75	1138	-111	-	-	269	-	3	283

SF	RR	P	QRS	QT	QTc	axis P	axis QRS	axis T
-	71 1/min	100 ms	124 ms	146 ms	380 ms	28°	412 ms	17°
-	848 ms	124 ms	146 ms	146 ms	380 ms	28°	412 ms	17°

DEVIATION AXE GAUCHE
DEFAULT DE CONDUCTION INTRAVENTRICULAIRE IMPRECIS
ECG NORMAL
RYTHME SINUSAL

NAADOT
16-11-2022